## APPENDIX B: EPLEY MANEUVER

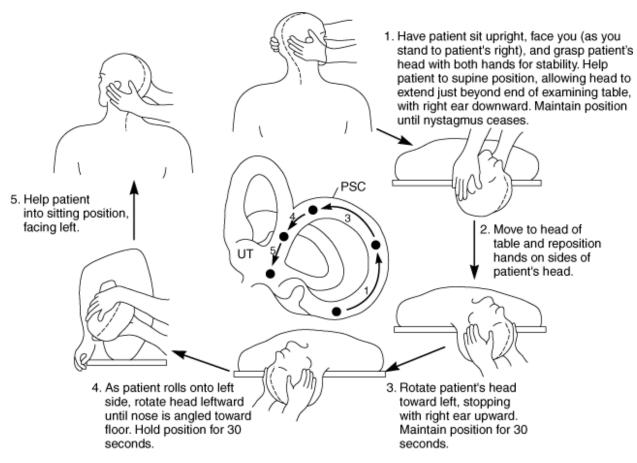

Source: Lalwani AK: Current Diagnosis & Treatment in Otolaryngology— Head & Neck Surgery, 2nd Edition: http://www.accessmedicine.com Copyright @ The McGraw-Hill Companies, Inc. All rights reserved.

## **EPLEY MANEUVER**

The patient is taken through four moves, starting in the sitting position with the head turned at a 45° angle toward the affected side.

- A. The patient is placed into the Dix-Hallpike position (supine with the affected ear down) until the vertigo and nystagmus subside.
- B. The patient's head is then turned to the opposite side, causing the affected ear to be up and the unaffected ear to be down.
- C. The whole body and head are then turned away from the affected side to a lateral decubitus position, with the head in a face-down position.
- D. The last step is to bring the patient back to a sitting position with the head turned toward the unaffected shoulder.